

Trypanosomiasis in an infant from India

Ira Shah, Uma S. Ali, Parmanand Andankar & Rajesh R. Joshi

Department of Pediatrics, B.J.Wadia Hospital for Children, Parel, Mumbai, India

Key words India; Maharashtra; *Trypanosoma brucei rhodesiense*; Trypanosomiasis

Human trypanosomiasis is endemic in Africa and South America. Human African Trypanosomiasis (HAT) also known as sleeping sickness is caused by *Trypanosoma brucei rhodesiense* (in East and South Africa) or *Trypanosoma brucei gambiense* (in West and Central Africa)¹. Disease due to *T.b. rhodesiense* progresses rapidly over weeks while disease due to *T.b. gambiense* tends to be chronic. In both the cases, infection leads to CNS involvement and if untreated even death. American trypanosomiasis known as Chagas disease is caused by *T. cruzi*². HAT is transmitted by tsetse fly while the American variety is transmitted by reduviid bugs. Human trypanosome infections like the ones seen in Africa and South America are unknown in India³. There have been only three documented cases of Trypanosomiasis reported from India. Two cases of self-limiting febrile illness due to *Trypanosoma lewisi* were reported in 1974⁴ of an adult couple who lived in a rat-infested village and symptoms resolved without specific treatment after two to three days. Repeat blood films taken eight weeks later were found negative. Another unusual case of *Trypanosoma evansi* was reported from rural parts of Chandrapur district in Maharashtra in an adult male farmhand with recurrent febrile episodes and he responded to suramin².

Human infection by animal species of *Trypanosoma* is not seen due to presence of trypanolytic factor in human serum². A one and a half month old girl staying in a rat infested house in Mumbai presented with fever, hepatosplenomegaly, thrombocytopenia and blood films teeming with multiple trypanosomes morphologically similar to *Trypanosoma lewisi*.

Case report: A one and a half month old girl born of non-consanguineous marriage presented with fever since 5 days on 1 September 2006. There was no cough, diarrhea, vomiting, refusal of feeds or lethargy. She was a full-term normal delivery with no antenatal or postnatal complications. She was on breast feeds and had received boiled cow's milk once. She had received only one dose of oral polio vaccine. She was a resident of Andheri, Mumbai and stayed in a flat that was infested by rodents. The parents were well. On examination, she was well-nourished and her vi-

tal parameters were normal. She was febrile and had hepatosplenomegaly. Other systemic examination was normal. Investigations showed hemoglobin of 8.5 g% with WBC count of 8800/mm³ (38% polymorphs, 60% lymphocytes and 2% eosinophils). Platelet count was reduced (77,000/mm³). Peripheral smear showed presence of trypanosomes which were suggestive of the *T. lewisi* species in view of large size of kinetoplast, pointed posterior of cell and lack of undulating membrane (Fig. 1). Serum aspartate transaminase (SGPT) was 171 IU/L and total proteins were 6.8 g/dl with serum albumin of 3.3 g/dl. Total bilirubin was 0.7 mg/dl and both prothrombin time (PT) and partial thromboplastin time (PTT) were prolonged (16 & 47 sec respectively). Renal function tests and serum electrolytes were normal. In view of symptomatic trypanosomiasis, an HIV ELISA test was done to rule out immunocompromised state which was negative. After hospitalization, the child continued to have fever for 4 days which then subsided on its own. Repeat investigations after 12 days of presentation showed normal platelet count (3,78,000/mm³) and SGPT decreased to 73 IU/L with albumin increasing to 3.5 g/dl and normalization of PT (15 sec) and PTT (33 sec). Repeated peripheral smear examination over a period of 15 days showed no trypanosomes

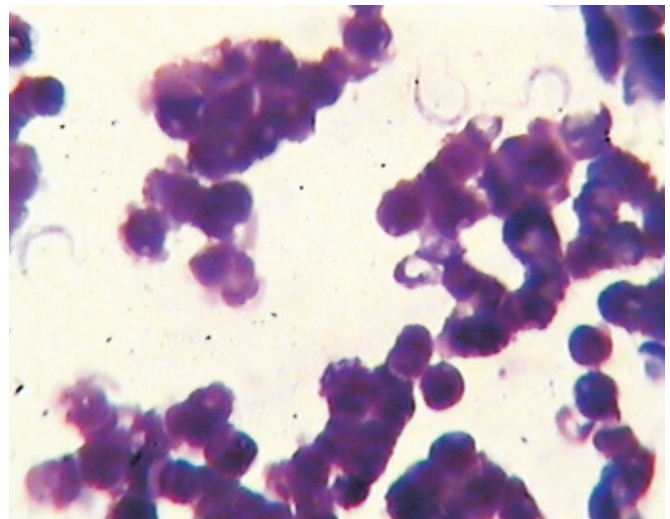

Fig. 1: Trypanosomes on peripheral blood film.

and child continued to remain asymptomatic and had regression of liver and spleen enlargement. The child was discharged and continues to do well on follow up.

Trypanosomiasis is confined to animals in India and *T. lewisi*, *T. evansi* have been found in camels, dogs and rodents in India⁵⁻⁷. *Trypanosoma lewisi* is a trypanosome of the sub-genus *Herpetosoma* and is a parasite of rats (*Rattus rattus* and *Rattus norvegicus*) transmitted by fleas. *Trypanosoma lewisi* has stringent species-specificity and cannot grow in other rodents such as mice. Rats are infected principally by oral route, through contamination by flea faeces or ingestion of fleas⁸. All trypanosomes of the sub-genus *Herpetosoma* are non-pathogenic to their vertebrate host⁸. There are only 4 cases of human *T. lewisi* around the world; 2 adults from India⁴, one from Malaysia⁹ and a child from The Gambia¹. The Gambian infant had CNS infection also and responded to malarosprol whereas the child from Malaysia who was also four month old responded without any specific treatment. In our patient also, the parasitemia resolved on its own without any specific treatment.

Humans are naturally resistant to infection by animal trypanosomes possibly because of a trypanolytic factor in the serum¹⁰. Also recent research suggests that for *T. brucei* an apolipoprotein leads to resistance to infection in human serum¹¹. Whether similar factors are important in controlling infections with *T. lewisi* is unknown. In our patient, we tested the child for a possible infection with HIV which was negative.

The usual duration of the incubation period of *T. b. gambiense* is months whereas *Herpetosoma* infections develop detectable parasitemia typically within 7 to 14 days of inoculation in rodents¹. This suggests that in our patient, transmission probably occurred due to exposure to the excreta of infected fleas in the environment in which the child was living. For early stage HAT, pentamidine is the drug of choice¹² whereas suramin is the drug of choice in *T. b. rhodesiense*. For CNS involvement, eflornithine or malarosprol have been used¹³.

Thus, to conclude, animal trypanosomiasis can infect humans given the right combination of environmental, host-related and organism-related factors and these patients should be managed diligently. Also, it will be necessary to determine whether other people in Mumbai also harbor trypanosoma infections.

ACKNOWLEDGEMENTS

Dr Wendi Bailey at Hospital for Tropical Diseases, London, United Kingdom and Dr Gareth Tudor Williams (St. Mary's Hospital, London, U.K.), contributed advice regarding the investigation of this case.

REFERENCES

1. Howie S, Guy M, Fleming L, Bailey W, Noyes H, Faye JA, *et al*. A Gambian infant with fever and unexpected blood film. *PLoS Med* 2006; Sep 3; e355.
2. Joshi PP, Shegokar VR, Powar RM, Herder S, Katti R, Salkar HR *et al*. Human trypanosomiasis caused by *Trypanosoma evansi* in India: The first case report. *Am J Trop Med Hyg* 2005; 73: 491-5.
3. Powar RM, Shegokar VS, Joshi PP, Dani VS, Tankhiwale NS, Truc P, *et al*. A rare case of human trypanosomiasis caused by *Trypanosoma evansi*. *Indian J Med Microbiol* 2006; 24: 72-4.
4. Shrivastva K, Shrivastva G. Two cases of trypanosoma (*Herpetosoma*) species infection of man in India. *Trans R Soc Trop Med Hyg* 1974; 68:143.
5. Pathak KM, Arora JK, Kapoor M. Camel trypanosomiasis in Rajasthan, India. *Vet Parasitol* 1993; 49: 319-23.
6. Singh B, Kalra IS, Gupta MP, Nauriyal DC. *Trypanosoma evansi* infection in dogs: seasonal prevalence and chemotherapy. *Vet Parasitol* 1993; 50:137-41.
7. Saxena VK, Miyata A. An unusual morphological type of *Trypanosoma (Herpetosoma) lewisi* detected in the blood of *Rattus norvegicus* in India. *J Commun Dis* 1993; 25: 15-7.
8. Desquesnes M, Ravel S, Cuny G. PCR identification of *Trypanosoma lewisi*, a common parasite of laboratory rats. *Kinetoplastid Biol Dis* 2002; 1: 2. Available from: <http://www.kinetoplastids.com/content/1/1/2> [accessed on October 15, 2006].
9. Johnson P. A case of infection by *Trypanosoma lewisi* in a child. *Trans R Soc Trop Med Hyg* 1933; 26: 467.
10. Howking F. The resistance of *Trypanosoma congolense*, *T. vivax* and *T. evansi* to human plasma. *Trans R Soc Trop Med Hyg* 1978; 72: 405-7.
11. Vanhamme L, Paturiaux-Hanocq F, Poelvoorde P, Nolan DP, Lins L, Van Den Abbeele J, *et al*. Apolipoprotein L-1 is the trypanosome lytic factor of human serum. *Nature* 2003; 422: 83.
12. *Control and surveillance of African trypanosomiasis*. Geneva: World Health Organization 1998: p.119.
13. Burri C, Nkunku S, Merolle A, Smith T, Blum J, Brun R, *et al*. Efficacy of new, concise schedule for malarosprol in treatment of sleeping sickness caused by *Trypanosoma brucei gambiense*: a randomised trial. *Lancet* 2000; 355: 1419.